



## ~ Diabetic Foot Ulcer~

This Wagner Grade III was present for one year and unresponsive to conventional therapy.



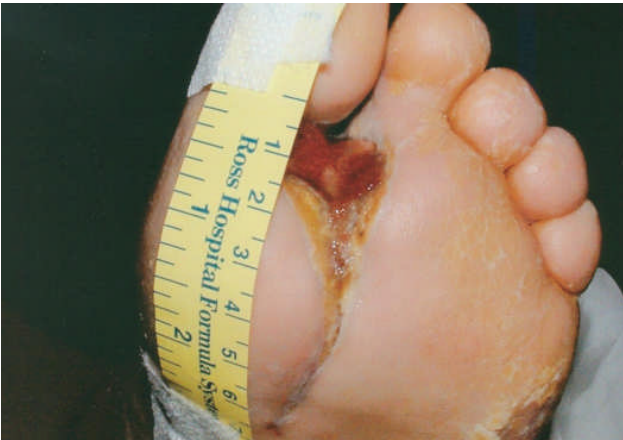

After 26 hyperbaric treatments.



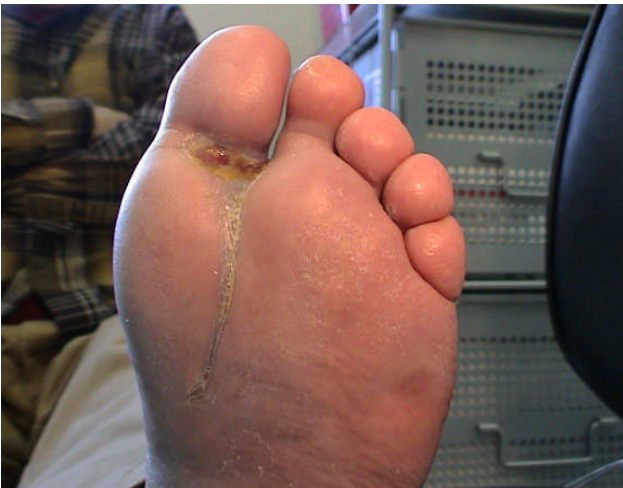

After 50 hyperbaric treatments.

Hyperbaric oxygenation prevents 75% of amputations in diabetic patients

These photographs are the property of Kenneth P. Stoller, MD, FAAP

Permission given by Dr. Stoller to the IHMA to publish on this CD (2004)

Assistant Clinical Prof, UNM HSC Dept Pediatrics

Hyperbaric Medical Center of New Mexico

404 Brunn School Rd #D

Santa Fe NM 87505

Ph: 505-955-8560

fax: 505-989-1587

[www.simplyhyperbarics.com](http://www.simplyhyperbarics.com)

[hbotnm@netzero.net](mailto:hbotnm@netzero.net)